# Evaluation of appendiceal mucinous neoplasms with a new classification system and literature review

Özgecan Gündoğar<sup>1</sup> [b, Elife Kımıloğlu<sup>1</sup> [b, Neslihan Komut<sup>1</sup> [b, Merve Cin<sup>1</sup> [b, Sibel Bektaş<sup>1</sup> [b, Doğan Gönüllü<sup>2</sup> [b, Ahmet Serkan İlgün<sup>2</sup> [b, Nusret Erdoğan<sup>1</sup> [b]

<sup>1</sup>Department of Pathology, University of Health Sciences Gaziosmanpaşa Taksim Training and Research Hospital, İstanbul, Turkey <sup>2</sup>Department of General Surgery, University of Health Sciences Gaziosmanpaşa Taksim Training and Research Hospital, İstanbul, Turkey

**Cite this article as:** Gündoğar Ö, Kımıloğlu E, Komut N, et al. Evaluation of appendiceal mucinous neoplasms with a new classification system and literature review. Turk J Gastroenterol 2018; 29: 532-42.

#### **ABSTRACT**

Appendiceal mucinous neoplasms constitute a diagnostic spectrum ranging from adenoma to mucinous adenocarcinoma. To date, many classification systems have been proposed to reflect the histomorphological diversity of neoplasms in this range and their clinical correspondence, and also to form a common terminology between the pathologist and clinicians. The aim of this review is to provide an updated perspective on the pathological features of appendiceal mucinous neoplasms. Using the 2016 Modified Delphi Consensus Protocol (Delphi) and the Eighth Edition of the American Joint Committee on Cancer (AJCC) Cancer Staging Manual, 19 cases presented from June 2011 to December 2016 were evaluated and diagnosed with appendiceal mucinous neoplasia. According to the Delphi, non-carcinoid epithelial tumours of the appendix were categorized in eight histomorphological architectural groups. These groups are adenoma, serrated polyp, low-grade appendiceal mucinous neoplasm, high-grade appendiceal mucinous neoplasm, mucinous adenocarcinoma, poorly-differentiated adenocarcinoma with signet-ring, signet-ring cell carcinoma and adenocarcinoma. The most common symptom was right lower quadrant pain. The median age of these cases was 60±15 years. There was a preponderance of females (F/M: 15/4). In our re-evaluation, six cases were diagnosed as serrated polyp. There were 11 cases in the LAMN group and two cases in the mucinous adenocarcinoma group. Using the Delphi and the AJCC manual, there were many changes in the classification, evaluation and treatment of appendiceal mucinous neoplasms. These classification systems have facilitated the compatibility and communication of clinicians and pathologists and have guided clinicians on treatment methods.

**Keywords:** Mucinous neoplasms, appendix vermiformis, gastrointestinal tract

## INTRODUCTION

Appendiceal tumors are rare neoplasms that are detected in approximately 1% of appendectomy specimens (1). Major categorization of the primary appendiceal neoplasms includes epithelial tumors, mesenchymal tumors, and lymphomas (2). Primary epithelial tumors of the appendix are classified as mucinous tumors, neuroendocrine tumors, and mixed glandular and endocrine tumors (3). The most common non-carcinoid tumors of the appendix are mucinous adenocarcinoma (4). Mucinous neoplasms of the appendix constitute a heterogeneous group of neoplasms ranging from adenoma to mucinous adenocarcinoma (2).

Various classification systems have been proposed by McDonald and Woodruff (5), Pai et al. (6), Misdraji et al. (7), Carr et al. (8,10), and the World Health Organization

(WHO) 2010 (9) guidelines (Table 1). In addition, the Eighth Edition of the American Joint Committee on Cancer (AJCC) Cancer Staging Manual was published in 2017 with important changes in the staging of low-grade appendiceal mucinous neoplasms (LAMNs) (11).

Carr et al. (8) reviewed appendiceal neoplasm cases in order to apply the changes in the classification system in accordance to the 2012 meeting of the Peritoneal Surface Oncology Group International and using the 2016 Modified Delphi Consensus Protocol (Delphi). They categorized non-carcinoid epithelial tumors of the appendix into eight histomorphological architectural groups: adenoma, serrated polyp, LAMN, high-grade appendiceal mucinous neoplasm (HAMN), mucinous adenocarcinoma (well/moderately/poorly differentiated), signet ring cell low-differentiated (mucinous) adenocarcinoma, signet

**ORCID IDs of the authors:** Ö.G. 0000-0003-3075-6063; E.K. 0000-0002-2708-1272; N.E. 0000-0002-2524-2343; S.B. 0000-0003-0248-9869; D.G. 0000-0002-8232-5209; N.K. 0000-0002-6441-3678; M.C. 0000-0002-0656-497X; A.S.İ. 0000-0002-4862-2891.

Corresponding Author: Özgecan Gündoğar; ozgecankarahan@hotmail.com Received: October 14, 2017 Accepted: April 7, 2018 Available online date: 17.08.2018 © Copyright 2018 by The Turkish Society of Gastroenterology · Available online at www.turkjgastroenterol.org DOI: 10.5152/tjg.2018.17605

**Table 1.** Various classification systems have been proposed by McDonald and Woodruff (5), Pai et al. (6), Misdraji et al. (7), Carr et al. (8,10), and the WHO 2010 (9) guideline

McDonald and Woodruff (5) (1940)	Carr et al. (10) (1995)	Misdraji et al. (7) (2003)	Pai et al. (6) (2009)	World Health Organization (2010)	Carr et al. (8) Modified Delphi Consensus (2016)
-Benign mucocele -Cystadenocarcinoma	-Mucocele -Hyperplastic polyp -Adenoma -Cystadenoma -Carcinoma -Cystadenocarcinoma -Mucinous tumors of uncertain malignant potential	-Low-grade appendiceal mucinous neoplasm -Mucinous adenocarcinoma -Discordant	-Mucinous adenoma -Low-grade mucinous neoplasm, low risk of recurrence -Low-grade mucinous neoplasm, high risk of recurrence -Mucinous adenocarcinoma	-Adenoma -Low-grade appendiceal mucinous neoplasm -Mucinous adenocarcinoma	-Adenoma -Serrated polyp -Low-grade appendiceal mucinous neoplasm -High-grade appendiceal mucinous neoplasm -Mucinous adenocarcinoma -Poorly differentiated (mucinous) adenocarcinoma with signet ring -(Mucinous) Signet ring cell carcinoma -Adenocarcinoma

**Table 2.** Using the 2016 Modified Delphi Consensus Protocol, Carr et al. (8) categorized non-carcinoid epithelial tumors of the appendix in eight histomorphological architectural groups

	Lesion	Terminology		
1	Adenoma (traditional colorectal type)	Tubular, tubulovillous, villous adenoma		
2	Tumor with serrated features	Serrated polyp		
3	Low-grade cytologic atypia and loss of the muscularis mucosa layer, pushing invasion, acellular mucin in the wall, mucin outside the appendix, submucosal fibrosis	Low-grade appendiceal mucinous neoplasm		
4	High-grade cytologic atypia without infiltrative invasion	High-grade appendiceal mucinous neoplasm		
5	Infiltrative invasion (single cells), desmoplasia	Mucinous adenocarcinoma		
6	Signet ring cells (≤50%)	Mucinous adenocarcinoma with signet cells		
7	Signet ring cells (>50%)	Signet cell carcinoma		
8	Adenocarcinoma (non-mucinous)	Adenocarcinoma		

ring cell (mucinous) adenocarcinoma, and adenocarcinoma (Table 2) (8).

The aim of the present study was to utilize a small case series and a detailed review of the literature to provide an updated perspective on the pathological features of the appendiceal mucinous neoplasms using the Delphi and the AJCC manual.

## **MATERIALS AND METHODS**

Using the Delphi and the AJCC manual, 19 cases from June 2011 to December 2016 were evaluated and diag-

nosed with appendiceal mucinous neoplasm using the WHO 2010 guidelines. These cases were evaluated considering the histomorphological and architectural findings and the literature.

Clinical data included patient age, sex, serum levels of tumor markers (carcinoembryonic antigen (CEA), cancer antigen (CA) 19-9, CA 125, and CA 15-3), and recurrence status. On macroscopic examination, the presence of dilatation and perforation, maximum diameter of the specimen, surgical border, and presence of mucin and on microscopic examination, the level of architectural and

cytologic atypia, intactness of the muscularis mucosa, submucosal fibrosis, hyalinization, presence of atrophy in the lymphoid tissue, presence of invasion pushing toward the appendiceal wall, desmoplasia, and presence of single cell invasion were examined by the same pathological experts, who then reached a consensus (Tables 3A, 3B). All macroscopic specimens of the cases were sampled and evaluated. Paraffin blocks containing formalin-fixated tissues were sliced into a thickness of 4 µm. Hematoxylin and eosin (H&E)-stained sections were available for review in 19 cases. Appendiceal mucinous neoplasms were categorized into eight groups according to the Delphi based on architectural and histomorphological findings and the degree of cytologic atypia (8) (Table 2).

## Statistical analysis

Descriptive statistics were used to summarize patient age, histomorphological findings, and first and last diagnoses. These were reported as mean, standard deviation, minimum, maximum, percent, and frequency. Statistical analyses were performed using the NCSS 10 (2015) (NCSS LLC, Kaysville, UT, USA).

## **RESULTS**

In the present study, 19 cases were diagnosed with appendiceal mucinous neoplasms by histomorphological and architectural findings. The incidence of appendiceal mucinous neoplasm was 1.4% in appendiceal tumors diagnosed from June 2011 to December 2016 at our hospital. The patients were re-examined using the updated counterparts of the previous diagnoses according to the Delphi and the AJCC manual. There were fewer groups in the previous classification systems, and the categories were not defined. After the WHO 2010 classification, there were no classification systems to identify appendiceal mucinous neoplasms. The modified Delphi recognized a persistent lack of uniform diagnostic terminology for appendiceal mucinous neoplasm.

The most common symptom was right lower quadrant pain. The median age of the cases was 60±15 (30-84) years. There was a preponderance of females (female-to-male (F/M) ratio: 15/4). On macroscopic examination, 14 (73%) out of the 19 cases had dilated appendiceal lumen, with a mean diameter of 2 cm. None of these cases had appendiceal rupture. Five cases had a history of accompanying extra-appendiceal tumors (serous ovarian carcinoma, renal cell carcinoma, endometrioid adenocarcinoma, carcinoid tumor, or rectal adenocarcinoma) because

these appendiceal tumors were found incidentally. Of the five cases, three had been diagnosed with LAMN, and two were diagnosed with serrated polyp. The mean follow-up time was 32 months, and none of the cases were reported to have recurrence. Only one patient died due to additional diseases.

Microscopic examinations of these cases were conducted according to the Delphi and the AJCC manual.

On re-evaluation, six cases were diagnosed with serrated polyp. While five of these cases did not require a change in classification, one previously diagnosed with hyperplastic mucosal was changed to the serrated polyp group according to the new classifications. One case showed high-grade dysplasia focally. The muscularis mucosa layer was intact (Figure 1-3). Three cases initially diagnosed with mucocele were evaluated and re-diagnosed with LAMN. Cytologic atypia, loss of the muscularis mucosa layer, submucosal fibrosis, hyalinization, presence of atrophy in the lymphoid tissue, and presence of acellular mucin inside the appendiceal wall were the histological findings leading to a correct diagnosis. While 6 (21%) cases did not show a change in classification, 1 (5%) case initially diagnosed with sessile serrated adenoma and 1 (5%) case initially diagnosed with mucinous cystadenoma were re-evaluated and diagnosed with LAMNs. The reason is that these cases were diagnosed in recent years using the Delphi, and the diagnostic criteria were clearly identified with this classification system. There were 11 cases in the LAMN group. Findings included low-

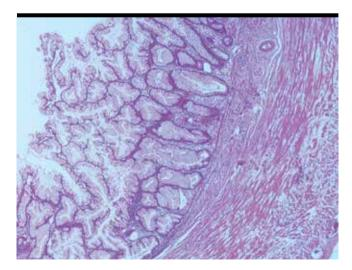

**Figure 1.** Serrated polyp without dysplasia resembling colorectal sessile serrated polyp that showing prominent serration at the top of the crypts. Muscularis mucosa is intact (H&E, ×40 magnification)

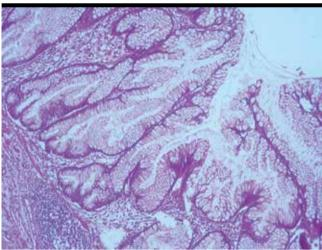

Figure 2. Serrated polyp showing crypt dilatation and horizontal shaped crypts. (H&E, ×100 magnification)

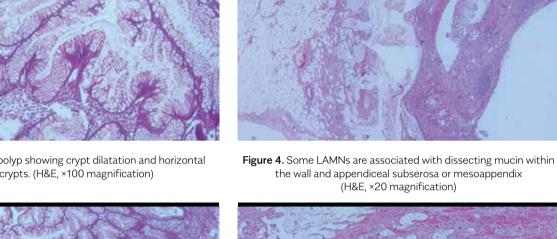

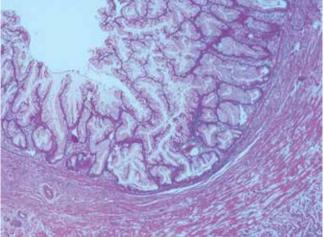

Figure 3. Mucosa with serrated features. The basal portion of the crypts are branched and appear flask or boot-shaped. Note that the muscularis mucosa is intact (H&E, ×40 magnification)

grade atypia in the epithelium (11 cases), loss of the muscularis mucosa layer (9 cases), submucosal fibrosis (11 cases), presence of acellular mucin inside the appendiceal wall (11 cases) (Figures 4, 5), appendiceal rupture (0 case), undulating or stratified epithelial growth (5 cases), lymphoid tissue atrophy (8 cases), and pushing invasion (1 case) (Figure 6, 7). In addition, the muscular layer was usually fibrotic and hyalinated (12 cases). Ten cases were diagnosed with Tis (in situ) with the AJCC manual because of muscularis propria layer intactness. Only one case was diagnosed with T4a with the AJCC manual because of acellular mucinous deposits on the visceral peritoneal surface. Two cases who

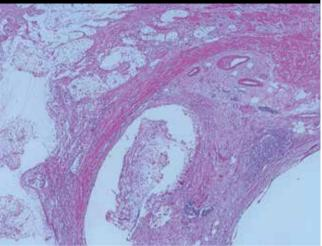

Figure 5. Presence of acellular mucin inside the appendiceal wall in LAMN (H&E, ×40 magnification)

showed infiltrative invasion and architectural complexity with desmoplasia were diagnosed with well-differentiated mucinous adenocarcinoma (Figure 8-10). In the first evaluation, these two cases were diagnosed with mucinous adenocarcinoma. One case with LAMN and two cases with mucinous adenocarcinoma showed mucin on the serosal surface, and none of the 19 cases showed surgical border positivity (Table 3a, 3b).

## **DISCUSSION**

Appendiceal mucocele was first described in 1842 by Rokitansky (12). The classification of appendiceal mu-

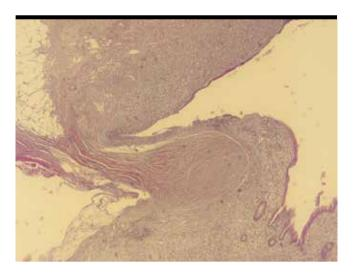

Figure 6. LAMNs frequently demonstrate a "pushing" pattern of growth into the wall of the appendix (H&E, ×40 magnification)

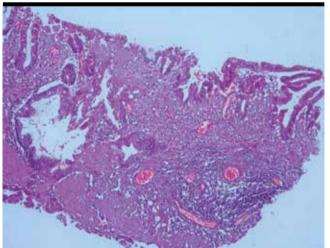

**Figure 8.** Infiltrative invasion. Architectural complexity in mucinous adenocarcinoma (H&E, ×100 magnification)

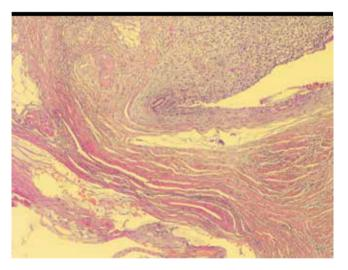

Figure 7. Pushing invasion in LAMN (H&E, ×40 magnification)

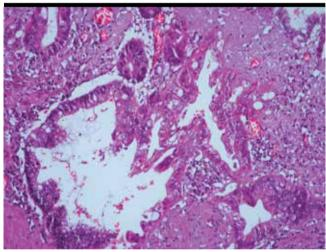

Figure 9. Architectural complexity in mucinous adenocarcinoma (H&E, ×200 magnification)

cinous neoplasm constitutes a very broad diagnostic spectrum ranging from adenoma to mucinous adeno-carcinoma (2). For this reason, there has been a need for the classifications regarding appendiceal mucinous neoplasms to be re-examined. Thus, in the present study, considering the literature, historical scientific advances, and changes in the classifications, 19 cases previously diagnosed with appendiceal mucinous neoplasm were re-evaluated.

The incidence of appendiceal tumors was 0.5%-2%. These tumors did not have typical clinical presentations, were often asymptomatic, and could be diagnosed in-

cidentally during imaging studies (12). The most common symptoms were right lower quadrant pain (27%), palpable abdominal mass (16%), weight loss (10%), and change in bowel habits (5%). A majority (61%) of our cases presented with abdominal pain, whereas others were detected incidentally. The mean age of these cases was 60±15 (30-84) years. There was a preponderance of females, which is consistent with the literature (F/M: 7/2) (7,13). On macroscopic examination, 14 (73%) out of the 19 cases had dilated appendiceal lumen with a mean diameter of 2 cm. Macroscopic findings were consistent with the literature. None of these cases exhibited appendiceal rupture.

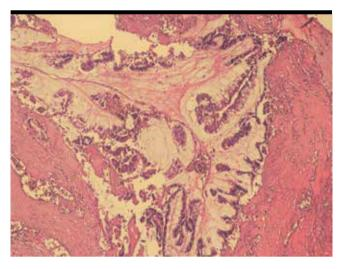

Figure 10. Small dissecting pools of mucin containing nests, glands, or single neoplastic cells (H&E, ×100 magnification)

On re-evaluation, six cases were diagnosed with serrated polyp. While five of these cases did not require a change in classification, one previously diagnosed with hyperplastic mucosal was changed to the serrated polyp group according to the new classification. Four cases initially diagnosed with mucocele, mucinous cystadenoma, and sessile serrated adenoma were re-evaluated and diagnosed with LAMNs. This is because the cases were diagnosed prior to 2016; they were re-evaluated using the Delphi, and the identifying diagnostic criteria were correctly and clearly identified with this classification system. There were 11 cases in the LAMN group. Findings included low-grade atypia in the epithelium (11 cases), loss of the muscularis mucosa layer (9 cases), submucosal fibrosis (11 cases), presence of acellular mucin inside the appendiceal wall (11 cases), appendiceal rupture (0 case), undulating or stratified epithelial growth (5 cases),

**Table 3a.** Demographic, clinical, and laboratory data and architectural and histomorphological findings of 19 cases who were diagnosed with appendiceal mucinous neoplasm

Case	Age (years)	Gender	First DX	Last DX	Diameter of the lumen (CM)	Epithelial serration	Epithelial atypia	Loss of muscularis mucosa layer	Submucosal fibrosis	Pushing invasion
1	40	М	Mucocele	LAMN	0.5	-	+	-	+	_
2	30	F	SA, focal HGD	SP, focal HGD	0.5	+	+	_	-	-
3	47	М	Mucocele	LAMN	2.5	_	-	-	+	-
4	35	F	LGMN	LAMN	6.5	_	+	+	+	-
5	65	F	Mucocele	LAMN	3	_	+	+	+	-
6	79	F	SP	SP	1.5	+	-	_	-	-
7	68	F	LGMN	LAMN	1.5	_	+	+	+	-
8	74	М	МС	LAMN	4	_	+	+	+	-
9	80	F	HC	SP	1	+	-	_	-	-
10	78	F	MAC	MAC, SRC	1	_	+	+	+	+
11	64	F	LAMN	LAMN	2.5	+	+	+	+	-
12	65	F	LAMN	LAMN	8.0	+	+	+	+	-
13	55	F	LAMN	LAMN	1.3	_	+	+	+	-
14	84	F	LAMN	LAMN	4	-	+	+	+	-
15	46	М	SSA	SP	1	+	-	-	_	-
16	68	F	SSA	LAMN	1.5	_	+	+	+	+
17	57	F	MAC	MAC	4.5	_	+	+	+	+
18	54	F	SSA	SP	0.5	+	-	_	_	_
19	61	F	SSA	SP	1.3	+	-	0	-	-

F: female; M: male; SA: serrated adenoma; SP: serrated polyp; SSA: sessile serrated adenoma; HP: hyperplastic polyp; LGD: low-grade dysplasia; HGD: high-grade dysplasia; MC: mucinous cystadenoma; SRC: signet ring cell; LGMN: low-grade mucinous neoplasm; EAC: endometrioid adenocarcinoma; LAMN: low-grade appendiceal mucinous neoplasm; RCC: renal cell carcinoma; MAC: mucinous adenocarcinoma; OSC: ovarian serous carcinoma; NET: neuroendocrine tumor; AC: adenocarcinoma

Table 3b. Histomorphological findings of 19 cases who were diagnosed with appendiceal mucinous neoplasm

Case	Infiltrative invasion	Acellular mucin on the wall	Epithelial growth	Loss of lymphoid aggregates	Extra- appendiceal mucin	Rupture	Surgical margin involvement	Other findings
1	-	+	-	-	_	-	_	
2	-	-	-	-	-	_	_	
3	-	+	-	-	-	_	_	
4	-	+	+	+	-	_	_	NET (WHO Grade I)
5	-	+	-	+	-	_	_	EAC (FIGO Grade I)
6	-	-	-	-	-	_	_	RCC+AC in the colon
7	-	+	+	+	-	_	_	
8	-	+	_	+	_	_	_	
9	-	-	_	-	_	_	_	
10	+	+	+	+	+	_	+	
11	-	+	-	+	-	-	-	AC in the rectum
12	-	+	+	+	-	-	Not evaluated	
13	-	+	_	+	-	-	_	
14	-	+	+	+	_	_	_	
15	-	-	-	-	-	-	-	
16	-	+	+	+	+	-	-	
17	+	+	+	+	+	-	-	
18	-	-	-	-	-	-	-	OSC
19	_	_	_	_	_	_	_	

F: female; M: male; SA: serrated adenoma; SP: serrated polyp; SSA: sessile serrated adenoma; HP: hyperplastic polyp; LGD: low-grade dysplasia; HGD: high-grade dysplasia; MC: mucinous cystadenoma; SRC: signet ring cell; LGMN: low-grade mucinous neoplasm; EAC: endometrioid adenocarcinoma; LAMN: low-grade appendiceal mucinous neoplasm; RCC: renal cell carcinoma; MAC: mucinous adenocarcinoma; OSC: ovarian serous carcinoma; NET: neuroendocrine tumor; AC: adenocarcinoma

lymphoid tissue atrophy (8 cases), and pushing invasion (1 case). In addition, the muscular layer was usually fibrotic and hyalinated (12 cases). The most important consideration in the diagnosis of LAMN is the evaluation of the presence of acellular mucin inside the wall and pushing invasion. Pushing invasion is where the tissue is pushed and expanded without causing destruction. These cases do not show desmoplasia, single cell invasion, or tumor budding. Two cases who presented with infiltrative invasion, architectural complexity with desmoplasia, and mucinous epithelium were diagnosed with well-differentiated mucinous adenocarcinoma. In the initial evaluation, these two cases had been diagnosed with mucinous

adenocarcinoma, and there was no diagnosis change in these cases.

Prognostic parameters include the presence of symptoms, perforation, operation type, increased tumor marker levels, and presence of a tumor at surgical borders for appendiceal mucinous neoplasms (1,14).

Visualization of the appendix and an increase of >15 mm in its size suggested specific appendiceal mucocele with 83% sensitivity and 92% specificity. Preoperative imaging studies were performed in eight of our cases, and these had similar findings. The major criterion for discrim-

ination between appendicitis and appendiceal mucinous neoplasms is a wall thickness >6 mm. The clinical signs of appendicitis and the clinical picture of mucin leakage following mucinous neoplasm rupture often cannot be distinguished from each other. Since appendiceal mucinous neoplasms and pseudomyxoma peritonei (PMP) are often diagnosed after the age of 50 years, computed tomography/magnetic resonance imagining studies are recommended for patients over this age presenting with signs of appendicitis (12).

Several tumor markers, including CEA, CA 19-9, and CA 125, have been reported to have diagnostic and prognostic significance in cases with mucinous neoplasms. A previous study stated that these markers can also be used in postoperative follow-up (12). Elevated CEA and CA 19-9 levels may indicate recurrence (15). In 2013, McFarlane et al. (16) described two rare cases of elevated CEA levels in mucinous cystadenoma. Only eight of our cases were tested for serum levels of the tumor markers CA 125, CEA, CA 19-9, and CA 15-3. However, they were not significant in terms of follow-up, treatment, prognosis, and recurrence.

There is no standard treatment protocol for cases with surgical border positivity. Arnason et al. (13) examined proximal surgical border in their LAMN cases. They treated 10 cases with surgical border positivity with only appendectomy and followed up their cases. They did not report recurrence during follow-up. For four cases in which a surgical border positivity hemicolectomy was performed, the surgical specimens did not show residual neoplastic epithelium (13). Our cases were followed up, and no recurrence was detected during the follow-up period. Only one case had surgical border positivity.

Even if LAMNs are spread across the peritoneum, the lymph nodes are generally not affected. Therefore, the role of right hemicolectomy in patients with widespread peritoneal disease is unclear (13). Recent studies have shown that appendectomy alone is curative for benign and grossly intact mucinous neoplasms. Right hemicolectomy is only recommended when there is a risk of ileocecal valve injury due to traumatic manipulation or protrusion of the tumor toward the cecal lumen. In order to determine whether right hemicolectomy is necessary, Gonzalez-Moreno and Sugarbaker recommended the sentinel lymph node approach, consisting of frozen examination of the lymph nodes found along the appen-

diceal artery inside the appendiceal mesentery. If there is no metastatic lymph node, right hemicolectomy is not indicated (17). Owing to these uncertainties regarding treatment approaches, one of our cases underwent right hemicolectomy due to a high risk of malignancy. Appendectomy alone was considered sufficient in 18 of our 19 cases, and they did not show recurrence during the follow-up period.

The most significant complication in appendiceal tumors is the development of PMP, which is an important factor affecting treatment and survival. PMP is the detection of neoplastic epithelium and mucin on the visceral and parietal peritoneum. It is not a histological term and is not used in the staging of appendiceal neoplasms. It represents the clinical syndrome of an appendiceal neoplasm with diffuse mucinous peritoneal involvement (11). It has been reported to cause death in 40% of patients 10 years after the initial diagnosis. Cytoreduction and hyperthermic intraperitoneal chemotherapy have been recommended for treatment (18). PMP was not reported in our cases.

Appendiceal mucinous tumors have shown different epithelial atypia, and the architectural structure and presence of extra-appendiceal mucin and neoplastic epithelium lead to changes in survival rate. For these reasons, this tumor classification had to be examined as a spectrum. In recent years, several researchers interested in this topic have used various classifications and examined their molecular patterns. We aimed to conduct a compendious evaluation of these classifications used throughout history. The literature was searched from 1940 to 2018 for published cases of appendiceal mucinous neoplasms.

In 1940, McDonald and Woodruff divided mucinous appendiceal tumors into two groups: benign mucocele and cystadenocarcinoma (5). Carr et al. (10) retrospectively examined 184 cases of mucocele, hyperplastic polyp, adenoma, cystadenoma, carcinoma, cystadenocarcinoma, and mucinous tumors with indeterminate malignancy potential. The study is important as it includes large series and clinicopathological examinations.

Misdraji et al. (7) examined 107 cases diagnosed between 1950 and 2000. Their findings indicated that 88 cases have LAMNs, 16 cases have mucinous adenocarcinoma, and 3 are categorized in the indeterminate class.

In 2009, Pai et al. (6) examined 106 cases with appendiceal mucinous neoplasm. The four groups included mucinous adenoma, low recurrence risk low-grade mucinous neoplasm, high recurrence risk low-grade mucinous neoplasm, and mucinous adenocarcinoma. In this classification, there was a difference between high-risk low-grade appendiceal tumors and mucinous adenocarcinoma in terms of survival. The most important information that should be given to the clinician is whether there are extra-appendiceal mucin and neoplastic epithelium and the degree of cytologic atypia in the epithelium (6,19).

In 2016, Carr et al. (8) used the modified Delphi during re-evaluation of appendiceal neoplasms. They were categorized into eight groups: serrated polyp, LAMN, HAMN, mucinous adenocarcinoma, poorly differentiated adenocarcinoma, signet ring cell, signet ring cell adenocarcinoma, and adenocarcinoma. According to the modified Delphi protocol, the term cystadenoma is no longer used. This is because mucinous adenoma implies that there is no potential for peritoneal dissemination, which is not true of LAMN (20). Instead, adenoma with low- or highgrade dysplasia or serrated polyp displaying serrated features, as in colonic sessile serrated adenoma, is the new term. The presence of low-grade cytologic atypia, together with one of the following, is defined as LAMN: loss of the muscularis mucosa layer, submucosal fibrosis, pushing invasion, dissection with acellular mucin in the wall, undulating or stratified epithelial growth, appendiceal

rupture, and presence of extra-appendiceal mucin and/or cells. Mucinous neoplasms that display similar structural features to LAMN, lack of infiltrative invasion, but highgrade atypia cytologically are also determined as HAMN. The term mucinous adenocarcinoma, however, is used for mucinous tumors displaying infiltrative invasion. Neoplasms that include signet ring cells with a ratio of <50% are determined as signet ring cell poorly differentiated (mucinous) adenocarcinoma; those with signet ring cells with a ratio of >50% are categorized as signet ring cell (mucinous) carcinoma. Non-mucinous adenocarcinomas that are similar to the traditional colorectal type are classified as adenocarcinoma (8). When diagnosing adenocarcinoma, the presence of tumor budding, discohesive cells and small glandular structures, and desmoplasia were taken into consideration. Desmoplastic response is characterized by proteoglycan-rich extracellular matrix and vesicular nuclei intertwined with active fibroblast/ myoblasts. This classification system is less effective than the previous classification systems. This system, which separates neoplasms into detailed groups, enables appendiceal mucinous neoplasms for the pathologist.

Eze et al. (21) classified appendiceal mucinous neoplasms as mucinous adenoma low-risk LAMN, highrisk LAMN, and mucinous adenocarcinoma. Their study classified LAMN into two groups for risk assessment for PMP. This category is different from the modified Delphi categories.

Table 4. AJCC 8th edition (11) staging of LAMN

	AJCC 8 <sup>th</sup> edition stage of LAMN	Definition
Definition of primary tumor (T)	pTis	LAMN that invades or pushes into the muscularis propria
	Т3	LAMN with acellular mucin or neoplastic mucinous epithelium extending into the subserosa
	T4a	LAMN that invades the serosal surface by acellular mucin or cellular tumor
	T4b	Tumor invades other organs or invades other colorectal segments directly
Definition of regional lymph node (N)	N0	No regional lymph node metastasis, presence of acellular mucin within the lymph node or tumor deposit
	N1	1-3 lymph node positive
	N2	≥4 lymph node positive
Distal metastasis (M)	M1a	Intraperitoneal acellular mucin
	M1b	Intraperitoneal metastasis containing tumor cells
	M1c	Non-peritoneal metastasis

A staging system specifically for LAMN, which shows the biologic behavior of these tumors and gives prognostic information, has been developed by the AJCC (22). Umetsu et al. (21) examined appendiceal neoplasms, and in 15% of these cases, acellular mucin was present beyond the muscularis propria, but the neoplastic epithelium was confined to the muscularis propria. None of these patients had recurrent disease at follow-up.

The AJCC has made significant changes to the staging of LAMN. LAMNs that invade the lamina propria, with or without muscularis mucosa, but not through the muscularis propria, are assigned to the newly created Tis LAMN category. Tumors (including acellular mucin) can involve the muscularis propria. The categories T1 and T2 are not used for LAMN classification.

Involvement of the subserosa is assigned to the T3 category. Tumors (including acellular mucin) that involve the serosal surface or directly invade organs are assigned to the T4 category. T4a tumors are characterized by localized involvement of the serosal surface by acellular mucin or cellular tumor. Category T4b tumors directly invade other organs (11) (Table 4).

For LAMNs, the depth of the appendiceal wall involvement is not a significant risk factor for recurrence (9).

#### CONCLUSION

The aim of the present study was to establish a common consensus and common terminology for clinicians and pathologists. Considering the 2016 Modified Delphi Consensus Protocol and the Eighth Edition of the AJCC Cancer Staging Manual, there are many changes and innovations in the classification, evaluation, and treatment of appendiceal mucinous neoplasms. These classification systems have facilitated the compatibility and communication between clinicians and pathologists and have guided clinicians on treatment methods.

The present study was evaluated according to certain histological and architectural features in this group. Although clinical findings were consistent with the literature, owing to the small sample size and the retrospective study design, larger-scale studies, including comparative survival analysis and long-term follow-up, are necessary. Prospective studies will be helpful for the improvement of appendiceal mucinous neoplasm treatment and survival rates.

Peer-review: Externally peer-reviewed.

**Author Contributions:** Concept - E.K., Ö.G.; Design - N.K., Ö.G., A.S.İ.; Supervision - N.E., M.C., S.B.; Resources - S.B., N.K.; Materials - E.K., M.C.; Data Collection and/or Processing - N.K., D.G., S.B., Ö.G.; Analysis and/or Interpretation - E.K., M.C., A.S.İ.; Literature Search - N.E., M.C., D.G.; Writing Manuscript - N.K., Ö.G.; Critical Review - N.E., D.G., S.B., A.S.İ.

**Conflict of Interest:** The authors have no conflict of interest to declare.

**Financial Disclosure:** The authors declared that this study has received no financial support.

#### **REFERENCES**

- 1. Fournier K, Rafeeq S, Taggart M, et al. Low Grade Appendiceal Mucinous Neoplasm of Uncertain Malignant Potential (LAMN-UMP): Prognostic Factors and Implications for Treatment and Follow-up. Ann Surg Oncol 2017; 1: 187-93. [CrossRef]
- 2. Tirumani SH, Fraser-Hill, Auer R, et al. Mucinous Neoplasms of the Appendix: A Current Comprehensive Clinicopathologic and Imaging Review. Cancer Imaging 2013; 13: 14-25. [CrossRef]
- 3. Odze RD, Goldblum JR. Surgical Pathology of the GI Tract, Liver, Biliary Tractand Pancreas. Philadelphia. Elsevier. 3th ed. 2015.p.779-802.
  4. Connor SJ, Hanna GB, Frizella FA. Appendicial Tumors: Retrospective Clinicopathologic Analysis of Appendicial Tumors from 7970 Appendectomies. Dis Colon Rectum 1998; 41: 75-80. [CrossRef]
- 5. Woodruff R, McDonald JR. Benign and malignant cystic tumors of the appendix. Surg Gynecol Obstet 1940; 71: 750-5.
- 6. Pai RK, Beck AH, Norton JA, Longacre TA. Appendiceal Mucinous Neoplasms Clinicopathologic Study of 116 Cases With Analysis of Factors Predicting Recurrence. Am J Surg Pathol 2009; 33: 1425-39. [CrossRef] 7. Misdraji J, Yantiss RK, Graeme-Cook FM, et al. Appendiceal mucinous neoplasms: a clinicopathologic analysis of 107 cases. Am J Surg Pathol 2003; 27: 1089-103. [CrossRef]
- 8. Carr NJ, Cecil TD, Mohamed F, et al. Peritoneal Surface Oncology Group International A Consensus for Classification and Pathologic Reporting of Pseudomyxoma Peritonei and Associated Appendiceal Neoplasia: The Results of the Peritoneal Surface OncologyGroup International (PSOGI) Modified Delphi ProcessAm J Surg Pathol 2016; 40: 14-26.
- 9. Carr NJ, Sobin LH. Adenocarcinoma of the appendix, In: Bosman FT, Carneiro F, Hruban RH et al. (eds) World Health Organisation Classification of Tumors of the Digestive System. IARC Press: Lyon, France; 2010; 122-5.
- 10. Carr NJ, McCarthy WF, Sobin LH, et al. Epithelial Noncarcinoid Tumors and Tumor-Like Lesions of the Appendix. Cancer 1995; 75: 757-68. [CrossRef]
- 11. Overman MJ, Asare EA, Compton CC, et al. Appendix-Carcinoma. Amin MB, editor. AJCC Cancer Staging Manual. 8th edition. Chicago; 2017.p.237-81.
- 12. Asenov Y, Korukov B, Penkov N, et al. Appendiceal mucocele Case Report and Review of the Literature. Chirurgia (Bucur) 2015; 110: 565-9.
- 13. Arnason T, Kamionek M, Yang M, et al. Significance of proximal margin involvement in low-grade appendiceal mucinous neoplasms. Arch Pathol Lab Med 2015; 139: 518-21. [CrossRef]

- 14. Shin R, Chai YJ, Park JW, et al. Ultimate Clinical Outcomes of Appendiceal Mucinous Neoplasm of Uncertain Malignant Potential. Ann Surg Oncol 2017; 24: 974-82. [CrossRef]
- 15. Padmanaban V, Morano WF, Gleeson E, et al. Incidentally discovered low-grade appendiceal mucinous neoplasm: a precursor to pseudomyxoma peritonei. Clin Case Rep 2016; 4: 1112-6. [CrossRef] 16. McFarlane ME, Plummer JM, Bonadie K. Mucinous cystadenoma of the appendix presenting with an elevated carcinoembryonic antigen (CEA): Report of two cases and review of the literature. Int J Surg Case Report 2013; 4: 886-8. [CrossRef]
- 17. Gonzalez-Moreno S, Sugarbaker PH. Radical appendectomy as an alternative to right colon resection in patients with epithelial appendiceal neoplasms. Surg Oncol 2017; 26: 86-90. [CrossRef]
- 18. Chua TC, Moran BJ, Sugarbaker PH, et al. Early and long-term outcome data of patients with pseudomyxoma peritonei from ap-

- pendiceal origin treated by a strategy of cytoreductive surgery and hyperthermic intraperitoneal chemotherapy. J Clin Oncol 2012; 30: 2449-56. [CrossRef]
- 19. Rouzbahman M, Chetty R. Mucinous tumours of appendix and ovary: an overview and evaluation of current practice. J Clin Pathol 2014; 67: 193-7. [CrossRef]
- 20. Valasek MA, Pai RK. An update on the diagnosis, grading and staging of appendiceal mucinous neoplasms. Adv Anat Pathol 2018; 25: 38-60.
- 21. Eze O, Jones R, Montgomery E. A practical approach for diagnosis of appendiceal mucinous neoplasms. Diagnostic Histopathology 2017; 23: 530-5. [CrossRef]
- 22. Umetsu SE, Shafizadeh N, Kakar S. Grading and staging mucinous neoplasms of the appendix: a case series and review of the literature. Human Pathol 2017: 69; 81-9. [CrossRef]