

## An unusual neurological complication in a patient with ulcerative colitis

Hayretdin Köklü¹, Evrim Kahramanoğlu Aksoy², Ömer Öztürk³, Rahşan Göçmen⁴, Seyfettin Köklü⁵

<sup>1</sup>Division of Gastroenterology, Department of Internal Medicine, Hacettepe University School of Medicine, Ankara, Turkey

<sup>2</sup>Division of Gastroenterology, Keçiören Training and Research Hospital, Ankara, Turkey

<sup>4</sup>Department of Radiology, Hacettepe University School of Medicine, Ankara, Turkey

<sup>5</sup>Division of Gastroenterology, Ankara, Turkey \*

Dear Editor,

A 60-year-old female was admitted to our clinic with fever, headache, weakness, and confusion. Her past medical history was unremarkable other than ulcerative colitis (UC), and she received 4 g/day mesalamine, 100 mg/day azathioprine, and 25 mg/day prednisolone on admission. Because of UC activation 1 month previously, azathioprine and prednisolone were initiated at initial doses of 50 and 40 mg/day, respectively. The prednisolone dose was decreased by 5 mg weekly, whereas the azathioprine dose was increased to 100 mg in the second week. Physical examination revealed that her body temperature was 38.4°C. She had right hemiparesis, neck stiffness, and confusion. Laboratory test results were as follows: hemoglobin level, 10.9 g/ dL (11.7-15.5 g/dL); white blood cell (WBC) count, 2×10<sup>3</sup>/µL (4.1–11.2×10<sup>3</sup>/µL); platelet count, 125×10<sup>3</sup>/ μL (159-388×10<sup>3</sup>/μL); neutrophil count, 1.7×10<sup>3</sup>/μL (1.8–6.4×10<sup>3</sup>/µL), and C-reactive protein level, 15.8 mg/ dL (0–0.3 mg/dL). Liver enzyme and creatinine levels were normal. Magnetic resonance imaging (MRI) findings of the patient were consistent with meningitis. Lumbar puncture was performed, and cell count of the cerebrospinal fluid (CSF) was 600/mm<sup>3</sup> WBCs, with 40% neutrophil and abundant erythrocytes. Gram-positive rods were detected in the Gram stain of CSF. Meropenem plus ampicillin was administered to the patient for a central nervous system (CNS) infection. Azathioprine was discontinued, and the prednisolone dose was gradually reduced (5 mg/1-4 day) because of the infection. The control cranial MRI in the second week revealed a left thalamo-mesencephalic abscess (Figure 1).

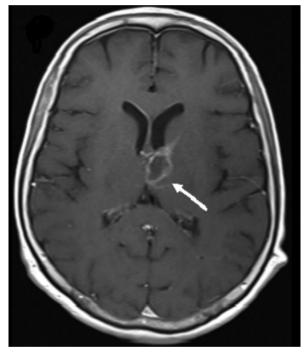

**Figure 1.** Cranial magnetic resonance image revealing left thalamo-mesencephalic abscess. The lesion is T2 hypointense and T1 hyperintense and has an irregularly contrast-enhanced rim. Diffusion-weighted imaging shows restricted diffusion in the central region of the lesion

*Listeria monocytogenes* (LM) was identified in the CSF culture. Meropenem was switched to gentamicin, and gentamicin plus ampicillin was continued for 1 month. The patient clinically improved, and the control cranial MRI in the sixth week showed a marked improvement of the abscess (Figure 2). She was discharged from the hospital with continuing treatment of 4 g/day mesalamine for UC.

<sup>&</sup>lt;sup>3</sup>Division of Gastroenterology, Yüksek İhtisas Training and Research Hospital, Ankara, Turkey

<sup>\*</sup>Working on his own office

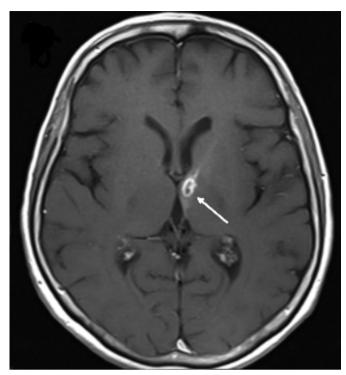

Figure 2. Magnetic resonance imaging 6 weeks after initiating treatment, which demonstrates a marked improvement of the lesion

Ulcerative colitis is a prototype of inflammatory bowel disease (IBD) that primarily affects the mucosa of the colon and rectum. Immunosuppressive therapies such as steroids, azathioprine, and anti-tumor necrosis factor (anti-TNF) agents (infliximab and adalimumab) are usually required during the course of the disease, which predispose the host to lifethreatening opportunistic infections. It was previously demonstrated that these agents increase the infection risk in IBD with the odds ratios (ORs) of 3.4 (95% CI, 1.8-6.2), 3.1 (95% Cl, 1.7-5.5), and 4.4 (95% Cl, 1.2-17.1) for corticosteroids, azathioprine/6-mercaptopurine, and infliximab, respectively. The infection risk is higher with a combination of immunosuppressive agents and is the highest in the first 3 months of treatment. An age of >50 years has been reported to be an independent risk factor for opportunistic infections (OR, 3; 95% CI, 1.2-7.2) (1).

*Listeria monocytogenes* is an opportunistic gram-positive bacterial pathogen that predominantly causes CNS infections in immunocompromised patients (2). CNS infections due to LM have been reported to be extremely rare in UC patients, and almost all cases are related to anti-TNF agents (3-5). Besides anti-TNF agent-related cases, one UC case complicated with LM has been reported in the literature; the case was related to azathioprine therapy (6). The current case is the second reported occurrence that is related to azathioprine therapy. The contributory factor for infection in this case appeared to be the older age of the patient and the combination therapy of azathioprine and prednisolone.

In the literature, various CNS infections due to LM have been reported in UC patients, including meningitis, encephalitis, cerebritis, and brain abscess. Patients generally present with fever, altered mental status, headache, and focal neurological findings (3-6). Culture, Gram stain, cell count, and glucose/ protein measurement of CSF; blood cultures; and cranial MRI are used for a definitive diagnosis (2). A combination of antibiotics is used for treating LM. Ampicillin plus gentamicin is the generally preferred combination of antibiotics and others include trimethoprim/sulfamethoxazole, erythromycin, vancomycin, and meropenem (2-4). The differential diagnosis of LM-related CNS infections in UC patients includes aseptic meningitis/meningoencephalitis, lymphocytic encephalomyeloneuritis, and other opportunistic agent-associated infections such as Toxoplasma gondii, Cryptococcus neoformans, and Mycobacterium spp. (7-12). The mortality rate of LM-related CNS infections has been reported to be 17%-62%, and LM cerebritis and cerebral abscess have a higher mortality rate than meningitis and meningoencephalitis. However, there are no data regarding the mortality rates in UC patients (2).

In conclusion, LM should be considered in UC patients, particularly elderly ones, with CNS symptoms/findings who are using not only anti-TNF agents but also other immunosuppressive drugs, including azathioprine and corticosteroids, and a combination of immunosuppressive agents.

## Ethics Committee Approval: N/A.

**Informed consent;** Written informed consent was obtained from the patient.

**Peer-review:** Externally peer-reviewed.

**Author Contributions:** Concept – H.K.; Design – H.K.; Supervision – S.K.; Resource – H.K.; Materials – H.K.; Data Collection and/or Processing – R.G.; Analysis and/or Interpretation – R.G; Literature Search – E.K.A., Ö.Ö.; Writing – H.K.; Critical Reviews – S.K.

**Conflict of Interest:** No conflict of interest was declared by the authors.

**Financial Disclosure:** The authors declared that this study has received no financial support.

## REFERENCES

- Toruner M, Loftus EV Jr, Harmsen WS, et al. Risk factors for opportunistic infections in patients with inflammatory bowel disease. Gastroenterology 2008; 134: 929-36. [CrossRef]
- 2. Mylonakis E, Hohmann EL, Calderwood SB. Central nervous system infection with Listeria monocytogenes. 33 years' experience at a general hospital and review of 776 episodes from the literature. Medicine (Baltimore) 1998; 77: 313-36. [CrossRef]
- Parihar V, Maguire S, Shahin A, et al. Listeria meningitis complicating a patient with ulcerative colitis on concomitant infliximab and hydrocortisone. Ir J Med Sci 2015; 185: 965-7. [CrossRef]
- 4. Chuang MH, Singh J, Ashouri N Katz MH, Arrieta AC. Listeria meningitis after infliximab treatment of ulcerative colitis. J Pediatr Gastroenterol Nutr 2010; 50: 337-9. [CrossRef]

## Köklü et al. Cranial abscess in ulcerative colitis

- Abreu C, Magro F, Vilas-Boas F, Lopes S, Macedo G, Sarmento A. Listeria infection in patients on anti-TNF treatment: report of two cases and review of the literature. J Crohns Colitis 2013; 7: 175-82. [CrossRef]
- 6. Soares-Fernandes JP, Beleza P, Cerqueira JJ, et al. Simultaneous supratentorial and brainstem abscesses due to Listeria monocy-togenes. J Neuroradiol 2008; 35: 173-6. [CrossRef]
- 7. Quispel R, van der Worp HB, Pruissen M, Schipper ME, Oldenburg B. Fatal aseptic meningoencephalitis following infliximab treatment for inflammatory bowel disease. Gut 2006; 55: 1056. [CrossRef]
- Tissot B, Visée S, Pilette C, Prophette B, Puechal X. Lymphocytic meningitis with infliximab for ulcerative colitis. Gastroenterol Clin Biol 2006; 30: 1420-2. [CrossRef]

- 9. Kraus JA, Nahser HC, Berlit P. Lymphocytic encephalomyeloneuritis as a neurologic complication of ulcerative colitis. J Neurol Sci 1996; 141: 117-9. [CrossRef]
- Murai H, Tokunaga H, Kubo I, et al. Myeloradiculitis caused by Cryptococcus neoformans infection in a patient with ulcerative colitis: a neuropathological study. J Neurol Sci 2006; 247: 236-8. [CrossRef]
- 11. Assimakopoulos SF, Stamouli V, Dimitropoulou D, et al. *Toxoplasma gondii* meningoencephalitis without cerebral MRI findings in a patient with ulcerative colitisunder immunosuppressive treatment. Infection 2015; 43: 589-93. [CrossRef]
- 12. James CS, Shuman JW. Ulcerative colitis complicating tuberculous meningitis. JAMA 1921; 76: 240-1. [CrossRef]